

Figure S1. The pooled DOR for US differentiate the benign and malignant ovarian masses

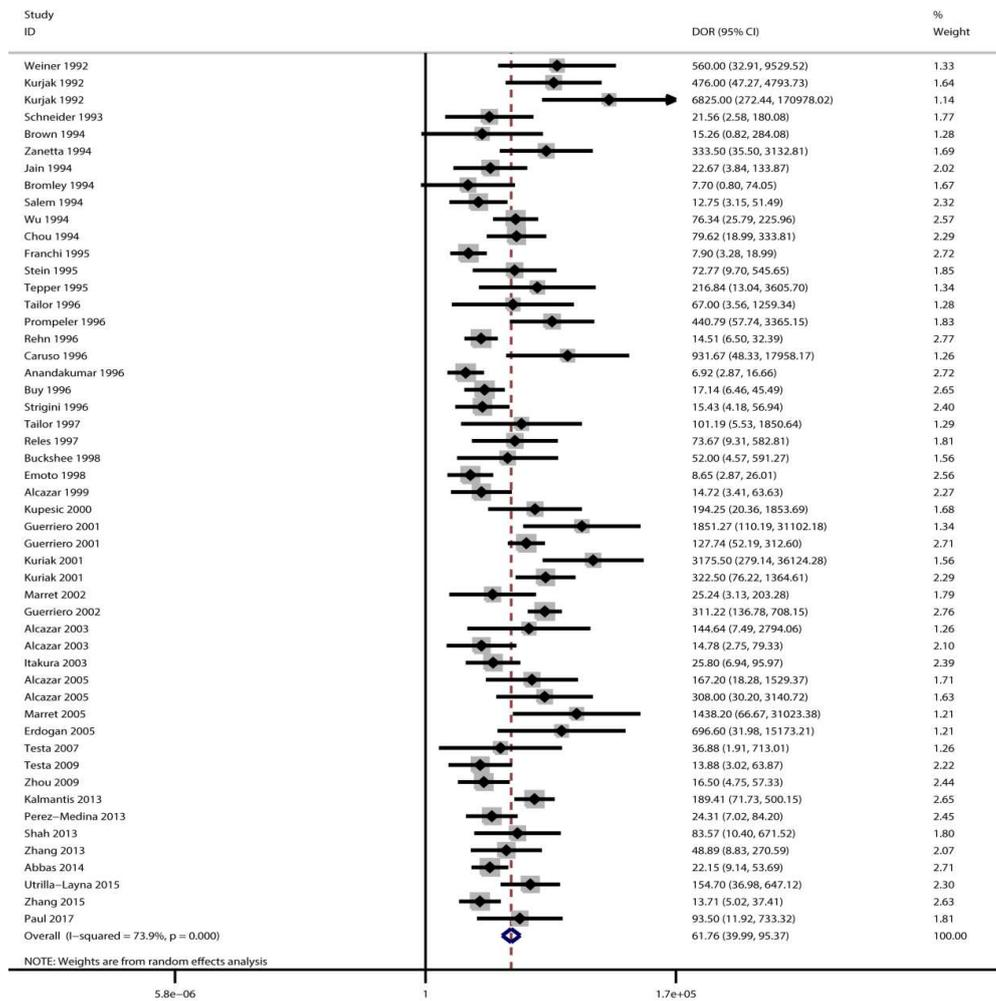

Figure S2. The pooled DOR for Doppler US differentiate the benign and malignant ovarian masses

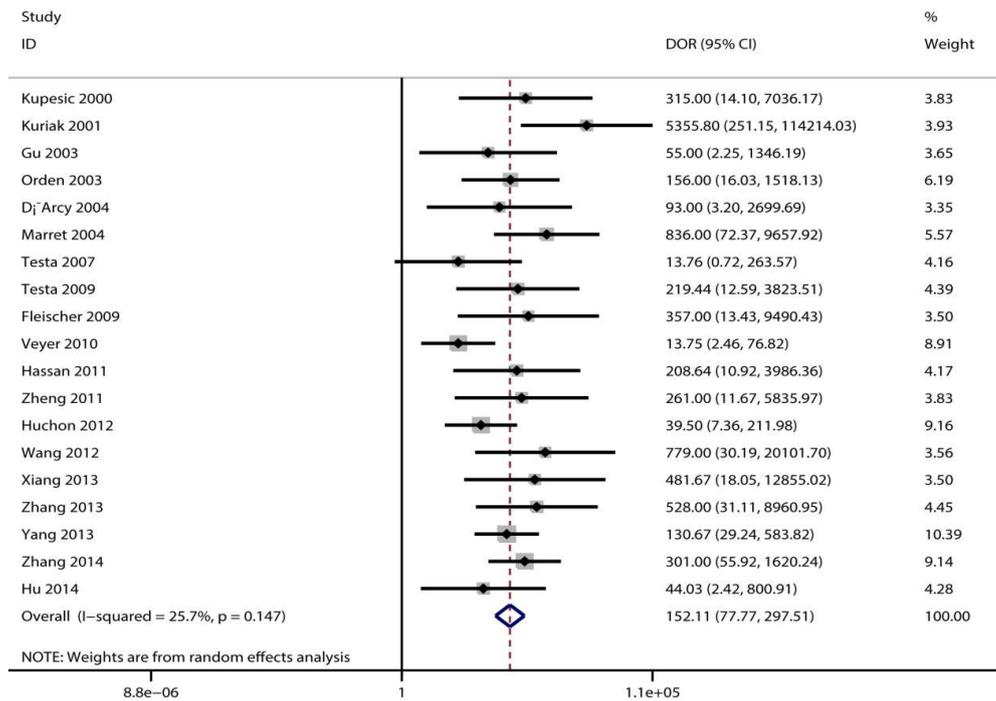

Figure S3. The pooled DOR for CEUS differentiate the benign and malignant ovarian masses